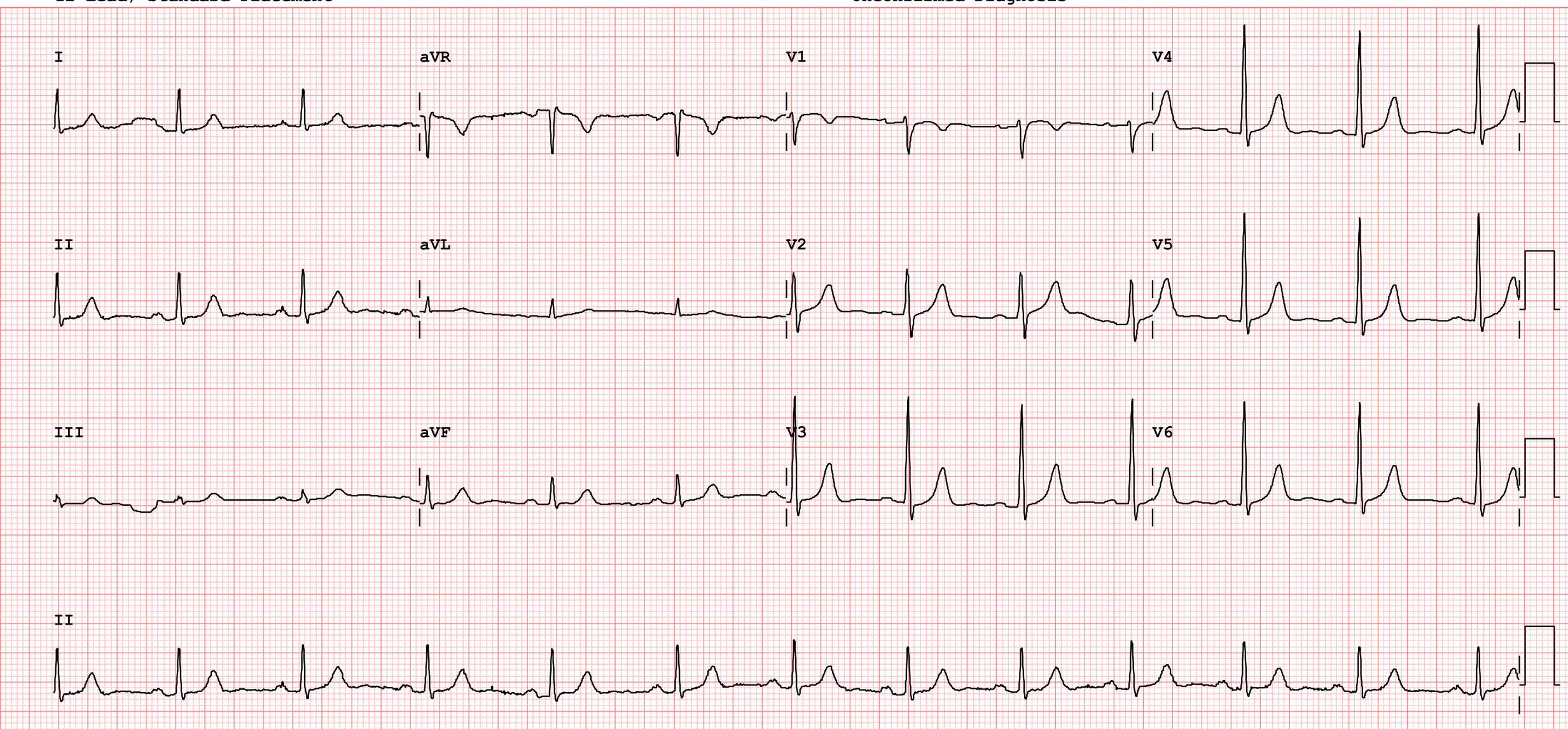
GAJJELA RAGHUPATHI 23/04/2021 18:31:18

43 Years Male SRINIVASA HEART CENTRE,HNK,WGL.

Rate	74	. SINUS RHYTHM	normal P axis, V-rate 50- 99
RR	811	. ABNORMAL R-WAVE PROGRESSION, EARLY TRANSITION	QRS area>0 in V2
PR	165		
QRSD	84		
QT	359		
QTcB	399		
QTcF	385		
--AXIS--			
P	44		
QRS	41	- OTHERWISE NORMAL ECG -	
T	52		

12 Lead; Standard Placement Unconfirmed Diagnosis



Device: Speed: 25 mm/sec Limb: 10 mm/mV Chest: 10.0 mm/mV F 60~ 0.15-150 Hz 100B CL P?